

## Journal of Pharmaceutical Research International

33(57A): 459-467, 2021; Article no.JPRI.75841

ISSN: 2456-9119

(Past name: British Journal of Pharmaceutical Research, Past ISSN: 2231-2919,

NLM ID: 101631759)

# A Retrospective Study of Adipocytic Tumours Received at a Tertiary Care Center

Neha Agarwal a#, Dr.Nithin Diwagar at and Ganthimathy Sekhar at\*

<sup>a</sup> Department of Pathology, Saveetha Medical College, Chennai, India.

Authors' contributions

This work was carried out in collaboration among all authors. All authors read and approved the final manuscript.

**Article Information** 

DOI: 10.9734/JPRI/2021/v33i57A34019

Open Peer Review History:

This journal follows the Advanced Open Peer Review policy. Identity of the Reviewers, Editor(s) and additional Reviewers, peer review comments, different versions of the manuscript, comments of the editors, etc are available here:

https://www.sdiarticle5.com/review-history/75841

Received 06 October 2021 Accepted 12 December 2021 Published 14 December 2021

Original Research Article

# **ABSTRACT**

**Introduction:** Adipocytic tumours comprise a large proportion of the vast histomorphological spectrum of soft tissue tumours. They range from benign lipomas to malignant liposarcomas with an entire range of various histological sub-types in between. Liposarcomas account for 15-20% cases of soft tissue sarcomas diagnosed. They are characterized with a high recurrence rate, progression to higher grade with time making their correct and prompt diagnosis imperative.

**Aims:** To analyze the clinicopathological profile of adipocytic tumours received at a tertiary care center over a period of three years. To determine the distribution of adipocytic tumours among different age groups and gender. To ascertain the most common site of occurrence/organ involved. To determine the most common histopathological subtypes among the benign and malignant adipocytic tumours.

Study Design: Retrospective Descriptive study.

Place and Duration of Study: Saveetha Medical College and Hospital, between July 2017-June 2020.

**Methodology:** All cases of adipocytic tumours (218) inclusive of both resection and biopsy specimens received during the study period were included and their case records were accessed. The demographic details were obtained from the case records at the Medical Records Division and the histomorphological findings from the histopathology registers at the Department of Pathology.

\*First year Post Graduate;

<sup>‡</sup>Professor

\*Corresponding author: E-mail: anthisekhar1960@gmail.com;

<sup>⊤</sup>First year P †Tutor;

**Results:** In this study, from a total of 20,767 specimens received at our tertiary care center during the period of study, 1.05% (218) were adipocytic tumours, of which 97.25% (212) were benign lipomas and 2.75% (6) were malignant liposarcomas. Out of the total number of malignant tumours (1050) received during the period of study, 2.95% (31) were soft tissue sarcomas, out of which 19.35% (6) cases were liposarcomas. Among the liposarcomas received at our center, 50% (3) cases were well differentiated liposarcoma, 33.3% (2) cases were pleomorphic liposarcoma and 16.7% (1) cases were dedifferentiated liposarcoma.

Keywords: Adipocytic tumours; lipoma; liposarcoma; well-differentiated liposarcoma; dedifferentiated liposarcoma.

## 1. INTRODUCTION

Soft tissue tumours exhibit vast variations in their histomorphology making them some of the most challenging diagnoses faced by pathologists worldwide. Adipocytic tumours form a large portion of these soft tissue tumours [1]. They range from benign lipomas to malignant liposarcomas with an entire spectrum of various histomorphological sub-types in between [2]. According to the WHO Classification of tumours of Soft tissue and Bone, benign adipocytic lesions include lipoma, lipomatosis, angiolipoma, myolipoma, spindle cell lipoma, and a new entity the atypical spindle cell/pleomorphic lipoma [2]. The lipomas are the most common soft tissue tumour in adults, comprising of at least 30% of all benign soft tissue tumours [2,3]., whereas liposarcomas comprise the more common soft tissue sarcoma (STS) subtypes, accounting for approximately 15% to 20% of all the soft tissue sarcomas [4]. Liposarcomas encompass a histologically diverse group of lesions ranging from locally aggressive well differentiated liposarcoma to highly malignant pleomorphic, myxoid and dedifferentiated liposarcomas, and a new addition- myxoid pleomorphic liposarcoma. Liposarcomas represent a significant proportion of consultation cases and the diagnosis of the histopathological subtype often poses challenge [5]. Among the liposarcomas, the well differentiated liposarcoma is a locally aggressive tumour, with high rates of local recurrence and a propensity to dedifferentiate [5]. Dedifferentiated liposarcoma is a highly malignant tumour, with very high chances of local recurrence and enormous metastatic potential [5]. Their high chances of recurrence, progression to a higher grade with time, and metastatic potential make an early and correct histopathological diagnosis of liposarcomas imperative.

# 2. MATERIALS AND METHODS

This study was conducted at Saveetha Medical College, Chennai, India. It was a retrospective

descriptive study wherein hematoxylin and eosinstained slides of sections of formalin fixed paraffin embedded tissue blocks of all cases of adipocytic tumours received at our tertiary care centre over a period of three years (July2017-June2020) were studied. All cases of adipocytic tumours inclusive of both resection and biopsy specimens received during the study period were included. The demographic details histomorphological findings were obtained from the case records at the Medical Records Department and the Histopathology registers in the Department of Pathology respectively. The tumours were classified according to the WHO classification of tumours of Soft tissue and Bone, 5<sup>th</sup> edition, Volume 3, 2020. Statistical analysis was done using descriptive statistics.

# 3. RESULTS

Among the total specimens (20767) received, 1.05% (218) were adipocytic tumours, of which 97.25% (212) were benign lipomas and 2.75% (6) were malignant liposarcomas. Of the total malignant tumours (1050) received during the period of study, 2.95% (31) were soft tissue sarcomas. Liposarcomas accounted for 19.35% (6) of the soft tissue sarcomas.

The maximum number of adipocytic tumours were found to occur in the age group of 21-50yrs. The lipomas exhibited an almost equal gender distribution. However, liposarcomas showed a slight male preponderance with 4 occurring in men and 2 in women. (Table 1).

In this study, lipomas were found to occur more commonly in the extremities and back. The liposarcomas were most commonly found to be localized in the retroperitoneum. (Table 2)

On gross examination of the lipoma specimens, it was observed that most of them presented as well circumscribed, encapsulated, soft tissue tumours except for the intramuscular lipoma

Table 1. Age and gender distribution of adipocytic tumours

Age									Hist	olologic	al su	btype						
distribution	Lipoma		Intramuscular Iipoma		Fibro Iipoma		Angio Iipoma		Spir	Spindlecel Llipoma		om sis	We II- differentiated Liposarcoma		De-different iated Liposarc oma		Pleomorphic Lip osarcoma	
	M	F	М	F	М	F	М	F	M	F	M	F	М	F	М	F	M	F
0-10yrs	0	2	-	-	-	-	-	-	-	-	-	-	-	-	-	-	-	-
11-20yrs	1	3	-	-	-	-	-	-	-	-	-	-	-	-	-	-	-	-
21-30yrs	22	19	-	-	1	1	2	-	-	-	2	1	-	-	-	-	-	-
31-40yrs	25	32	-	1	1	-	-	-	-	-	-	-	-	1	-	-	1	-
41-50yrs	28	30	-	-	-	-	1	-	-	-	1	-	-	-	-	-	-	-
51-60yrs	13	8	-	1	-	-	-	-	1	-	3	-	-	1	-	-	-	-
61-70yrs	6	2	-	-	-	-	-	-	-	-	-	-	1	-	1	-	1	-
71-80yrs	3	2	-	-	-	-	-	-	-	-	-	-	-	-	-	-	-	-
Total	98	98	0	2	2	1	3	0	1	0	6	1	1	2	1	0	2	0

Table 2. Site distribution of different histological subtypes of adipocytic tumours

Site	Histological subtypes											
	Lipoma	Intramuscula rlipoma	Fibrolip oma	Angiolipoma		Lipomatosis		De- ifferentiate d Liposarcoma	Pleomorphic Liposarcoma	Total		
UL	56	1	-	2	-	4	-	-	-	63		
LL	39	1	1	-	-	1	-	-	-	42		
Back	51	-	-	1	-	-	-	-	-	52		
Chest wall	8	-	-	-	-	-	1	1	-	10		
Ant Abdominal wall	11	-	_	-	-	1	-	-	-	12		
Neck	8	-	1	-	1	1	-	-	-	11		
Forehead	11	-	_	-	-	-	-	-	-	11		
Saclp	5	-	1	-	-	-	-	-	-	6		
Hernial sac	5	-	-	-	-	-	-	-	-	5		
Appendix	1	-	_	-	-	-	-	-	-	1		
Mandible	1	-	-	-	-	-	-	-	-	1		
Retroperitoneum	_	-	-	-	-	-	2	1	1	4		

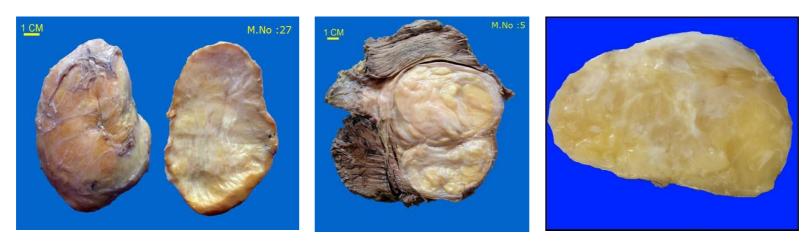

Fig. 1. Gross appearance of lipomas

a) Lipoma: Subcuticular tumour with a smooth external surface, covered by thin transparent capsule having a yellowish and greasy cut surface. b) Intramuscular lipoma: Solid well circumscribed tumour with a yellowish-white cut surface, surrounded by skeletal muscle bundles with non-infiltrating pushing margins. c) Fibrolipoma: Received a skin covered mass with yellowish greasy cut surface

which was poorly circumscribed. Their sizes ranged from 0.5 cm to 12.5 cm. The smallest was located in the upper arm and the largest in the anterior abdominal wall. The cut surface of these tumours was yellow or tan white in colour and they were greasy to touch (Fig. 1).

On gross examination of the retroperitoneal liposarcomas all of them had smooth, lobular external surface which was grey white to grey brown in colour and a grey white to greasy yellow appearance of the cut surface with few areas of hemorrhage present.

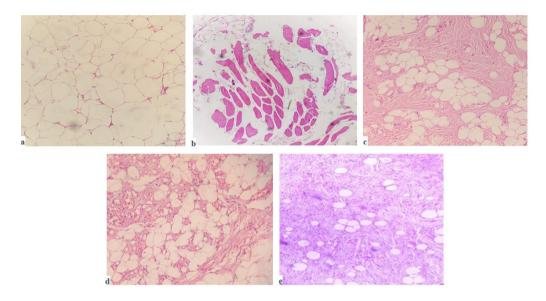

Fig. 2. Microscopic appearance of lipomas

a) Lipoma (H&E 10x): Mature adipocytes arranged in lobules separated by delicate vascular septae. b) Intramuscular lipoma (H&E 10x): Diffuse skeletal muscle infiltration by adipocytes and atrophy of entrapped muscle fibers. c) Fibro lipoma (H&E 10x): Mature adipocytes admixed with fibrous connective tissue and separated by fibrous septae with few interspersed areas of hylanisation present. d) Angiolipoma (H&E 10x): Mature adipocytes separated by a network of blood vessels, perivascular and interstitial fibrosis and a few vascular channels containing fibrin thrombi. e) Spindle cell lipoma (H&E 10x): Thin uniform spindle cells having single elongated nucleus, arranged in short parallel bundles, mature adipocytes and ropy collagen

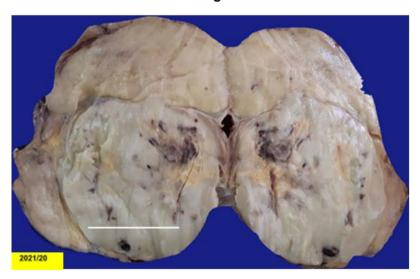

Fig. 3. Gross appearance of dedifferentiated liposarcoma

Dedifferentiated liposarcoma: Tan white solid multinodular soft tissue mass measuring –

25x22x12cm with fleshy cut surface with variable grey-white and yellow areas.

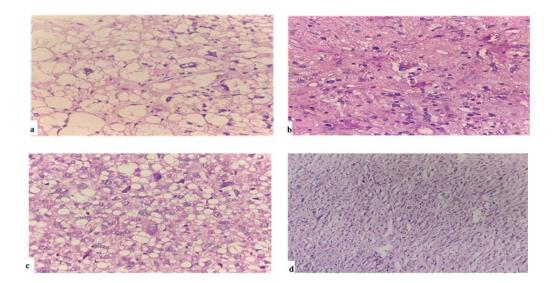

Fig. 4. Microscopic appearance of liposarcomas

a) Well differentiated liposarcoma (H&E 40x): Mature adipocytes of varying sizes separated by fibrotic bands of stroma containing spindle cells. Focal adipocytic nuclear atypia with hyperchromasia and scattered lipoblasts (multivacuolated large cells with cytoplasmic vacuolation and nuclear indentation) present. b) Well differentiated liposarcoma (Inflammatory subtype) (H&E 40x): Presence of chronic inflammatory cells scattered in a fibro-collagenous stroma with sparse atypical multinucleate cells which obscured the adipocytes. c)
 Pleomorphic Liposarcoma (H&E 40x): Numerous pleomorphic lipoblasts in a background of a high-grade pleomorphic sarcoma, and spindle cells arranged in short fascicles. d)
 Dedifferentiated liposarcoma (H&E 40x): Areas of dedifferentiation showing uniform spindle cells with nuclear atypia, arranged in fascicles, storiform pattern and sheets

**Table 3. FNCLCC Grading of Liposarcomas** 

WHO subtype of	Differentiation	Mitosis count	Tumour necrosis	FNCLCC Gr
liposarcoma	score	score	score	Sco
Well-differentiated	1	1	0	Grade: 1/ Sc
Well-differentiated	1	1	0	Grade: 1/Sco
Well-differentiated	1	1	0	Grade: 1/Sco
Pleomorphic	3	1	1	Grade: 2/Sco
Pleomorphic	3	2	2	Grade: 3/Sco
Dedifferentiated	3	1	1	Grade: 2/Sco

Liposarcomas were graded using the FNCLCC grading system. All cases of well differentiated liposarcomas were found to be of grade 1. In case of pleomorphic liposarcomas, 1 case was of grade 2 and the other grade 3. The dedifferentiated liposarcoma was of FNCLCC grade 2.

# 3. DISCUSSION

Even though soft tissue tumours are a common entity, our knowledge about these tumours is still limited. Soft tissue pathology is a very dynamic and rapidly evolving field, especially in the current scenario of molecular pathology.

Incidence of soft tissue tumours as reported by Enzinger F.M. & W.W. Weiss (1983), Robbins et al (1994) and Myhre Jenson et al (1981) is 0.8-1%, 0.8% and < 2% respectively. A major portion of this is formed by benign soft tissue tumours, which outnumber the malignant sarcomas by a large margin.

In our study, among the total specimens (20767) received at our tertiary care center over a three-year period 1.05% (218) were adipocytic tumours, of which 97.25% (212) were benign lipomas and 2.75% [6]. were malignant liposarcomas. This was concordant with the study done by Jhonson CN et al [6].

Soft tissue sarcomas constitute only 1% of all malignant neoplasms as reported by Hui JY, Bill KL et al and Oniscu A et al [5,7-9]. However, they are responsible for almost 2% of all deaths attributed to malignancies [3]. As per the inclusion criteria of this study, soft tissue sarcomas constituted 2.95% (31) of all the malignant tumours (1050) reported during the study period, which was almost three times the incidence reported in other studies.

Liposarcomas accounted for 19.35% (6/31) of all the soft tissue sarcomas studied. This was in accordance with the findings of Dei Tos AP, Lee AT et al, Hui JY, Bill KL et al, Stock N, Creytens D, Vos M et al, Yang L et al and Knebel C et al, which concluded that liposarcomas were one of the more common subtypes, accounting for almost 20% of all soft tissue sarcomas [1,4,7,8,10-14]..

As reported in earlier studies published by Jhonson CN et al and Hui JY, lipomas in this study too showed a slight male preponderance with the incidence of cases peaking in the age group of 31-60yrs [6,7]. They were most commonly located in the upper limbs followed by the back and lower extremities as reported in other studies [6,15]..

The histological variants of benign lipomatous lesions encountered during the course of this study included, 3 cases each of fibrolipoma and angiolipoma, 2 cases of intramuscular lipoma and 1 case of spindle cell lipoma [2]..

Studies conducted by Lee AT et al, Thway K et al and Bill KL et al concluded that well differentiated liposarcoma and dedifferentiated liposarcoma account for the majority of the cases of liposarcoma diagnosed in adults [4,8,16].. In this study too, well differentiated liposarcoma accounted for 50% (3) of the cases of liposarcomas, similar to the findings published in studies [1,4,8,12-14]. Pleomorphic liposarcoma and dedifferentiated liposarcoma constituted 33.3%(2) and 16.7%(1) of cases respectively, which far exceeded the proportion of these malignant tumours reported in the studies undertaken by Dei Tos AP, Vos M et al and Yang L et al. [1,12,13]..

In studies published by Yang L et al and Anderson WJ et al, pleomorphic liposarcoma was one of the rarest variants of liposarcoma reported, accounting for less than 5% cases. Whereas, in the studies published by Dei Tos AP, Vos M et al and Wang L et al, it

accounted for 5-15% of the cases [1.12.13.17.18].

Dedifferentiated liposarcoma contributed to 15-20% of liposarcoma cases in studies published by Lee AT et al, Knebel C et al and Thway K et al [4,14,16].. However, it accounted for only 13.9% cases of liposarcoma in an Asian population [14]..

Upon re-examination of H&E-stained sections of liposarcomas we did not come across any case of the new histological subtype of liposarcoma – Myxoid Pleomorphic Liposarcoma [19,20]..

Yang L et al and Bagaria SP et al reported that liposarcoma accounted for 45-50% of all retroperitoneal sarcomas [13,21]. In this study also, similar to the findings of Johnson CN et al, Bill KL et al, Thway K et al and Dantey K et al, retroperitoneum was found to be the most common site of localization for liposarcomas [5,6,8,16,22]. Some researchers have reported the lower extremities as being the most common site involved followed by retroperitoneum [4,7,23,24]..

Liposarcomas were graded using the FNCLCC grading system [2]. The highest FNCLCC grade of 3 was attributed to 1 case of pleomorphic liposarcoma while the other case was of grade 2. All cases of well differentiated liposarcomas were found to be of grade 1. The dedifferentiated liposarcoma was of FNCLCC grade 2 [2,25].

# 4. CONCLUSION

Adipocytic tumours comprise a large proportion of the vast histomorphological spectrum of soft tissue tumours. Soft tissue tumours are rare entities and are often ignored by the patients because they most often present as painless masses. This makes it imperative for clinicians to be aware of these entites, to diagnose them early and ensure better management of these cases. Even though several advancements have been made in the field of molecular pathology with respect to liposarcomas, histopathological examination remains the gold standard for proper diagnosis and sub-classification of these tumours. Grading of these tumours helps in further finessing the diagnosis and correlates well with the tumour behaviour impacting prognosis and determining the apt treatment for the case. Most of the liposarcomas are deep seated tumours commonly developing in the retroperitoneal region, making their complete excision a challenge. These tumours if not excised in toto can then progress to a higher grade with greater metastatic potential. Hence, a prompt and accurate diagnosis of these neoplasms is of the utmost importance to ensure better patient management and survival.

## **CONSENT**

It is not applicable.

#### ETHICAL APPROVAL

The Institutional Review Board approval was obtained and preserved by author(s).

## **COMPETING INTERESTS**

Authors have declared that no competing interests exist.

## **REFERENCES**

- Dei Tos AP. Lipomatous tumours. Current Diagnostic Pathology. 2001 Mar 1;7(1):8-16.
- WHO Classification of Tumours, 5th Edition, Volume 3: Soft Tissue and Bone Tumours. 5<sup>th</sup> ed. Lyon (France): International Agency for Research on Cancer: 2020.
- Horvai A, Bones, Joints and Soft Tissue Tumours, In: Kumar V, Abbas AK, Aster JC. Robbins and Cotran Pathologic Basis of Disease. 10<sup>th</sup> ed. Chennai: Thomson Press India Ltd. 2020;1171-1216.
- 4. Lee AT, Thway K, Huang PH, Jones RL. Clinical and molecular spectrum of liposarcoma. Journal of Clinical Oncology. 2018 Jan 10;36(2):151.
- Liposarcomas. In: Goldblum JR, Folpe AL, Weiss WS. Enzinger & Weiss's Soft Tissue Tumors.7<sup>th</sup> ed. Philadelphia, PA: Elsevier: 2020. p [520-563]..
- 6. Johnson CN, Ha AS, Chen E, Davidson D. Lipomatous soft-tissue tumors. JAAOS-Journal of the American Academy of Orthopaedic Surgeons. 2018 Nov 15;26(22):779-88.
- 7. Hui JY. Epidemiology and etiology of sarcomas. Surg Clin North Am. 2016 Oct 1;96(5):901-14.
- 8. Bill KL, Casadei L, Prudner BC, Iwenofu H, Strohecker AM, Pollock RE. Liposarcoma: molecular targets and therapeutic implications. Cellular and Molecular Life Sciences. 2016 Oct 1;73(19):3711-8.

- Oniscu A, Salter D. Pathology of soft tissue tumours. Surgery (Oxford). 2020 Feb 1;38(2):61-4.
- Stock N. Adipocytic tumors. InAnnales de pathologie 2014 Dec 20 (Vol. 35, No. 1, pp. 41-53).
- Creytens D. What's new in adipocytic neoplasia?. Virchows Archiv. 2020 Jan 1:1-1.
- Vos M, Koseła-Paterczyk H, Rutkowski P, van Leenders GJ, Normantowicz M, Lecyk A, Sleijfer S, Verhoef C, Grünhagen DJ. Differences in recurrence and survival of extremity liposarcoma subtypes. European Journal of Surgical Oncology. 2018 Sep 1;44(9):1391-7.
- Yang L, Chen S, Luo P, Yan W, Wang C. Liposarcoma: Advances in Cellular and Molecular Genetics Alterations and Corresponding Clinical Treatment. Journal of Cancer. 2020;11(1):100.
- 14. Knebel C, Lenze U, Pohlig F, Lenze F, Harrasser N, Suren C, Breitenbach J, Rechl H, von Eisenhart-Rothe R, Mühlhofer HM. Prognostic factors and outcome of Liposarcoma patients: a retrospective evaluation over 15 years. BMC Cancer. 2017 Dec 1;17(1):410.
- Benign lipomatous tumors. In: Goldblum JR, Folpe AL, Weiss WS. Enzinger & Weiss's Soft Tissue Tumors. 7<sup>th</sup> ed. Philadelphia, PA: Elsevier: 2020;476-519.
- Thway K, Jones RL, Noujaim J, Zaidi S, Miah AB, Fisher C. Dedifferentiated liposarcoma: updates on morphology, genetics, and therapeutic strategies. Advances in Anatomic Pathology. 2016 Jan 1;23(1):30-40.
- 17. Anderson WJ, Jo VY. Pleomorphic liposarcoma: updates and current differential diagnosis. In Seminars in Diagnostic Pathology. 2019 Mar 1;36(2):122-128. WB Saunders.
- 18. Wang L, Luo R, Xiong Z, Xu J, Fang D. Pleomorphic liposarcoma: an analysis of 6 case reports and literature review. Medicine. 2018 Feb;97(8).
- Creytens D, Alaggio R. Myxoid pleomorphic liposarcoma. In Soft Tissue and Bone Tumours: WHO Classification of Tumours, 5th edition, volume 3 2020.
- Kuhn KJ, Cloutier JM, Boutin RD, Steffner R, Riley G. Soft tissue pathology for the radiologist: a tumor board primer with 2020 WHO classification update. Skeletal Radiology. 2020 Aug 2;1-4.

- 21. Bagaria SP, Gabriel E, Mann GN. Multiply recurrent retroperitoneal liposarcoma. Journal of Surgical Oncology. 2018 Jan;117(1):62-8.
- 22. Dantey K, Schoedel K, Yergiyev O, Bartlett D, Rao UN. Correlation of histological grade of dedifferentiation with clinical outcome in 55 patients with dedifferentiated liposarcomas. Human Pathology. 2017 Aug 1;66:86-92.
- Santoscoy JF, Castillo RP, Jose J, Madrazo BL, Casillas VJ. Liposarcoma: A Pictorial and Literature Review. Journal of Clinical Research in Radiology. 2018; 1(1):1-2.
- 24. Kammerer-Jacquet SF, Thierry S, Cabillic F, Lannes M, Burtin F, Henno S, Dugay F, Bouzille G, Rioux-Leclercq N, Belaud-Rotureau MA. Stock N. Differential diagnosis of atypical lipomatous tumor/well-differentiated liposarcoma and dedifferentiated liposarcoma: utility of p16 in combination with MDM2 and CDK4 immunohistochemistry. Human Pathology. 2017 Jan1;59:34-40.
- General Considerations In: Goldblum JR, Folpe AL, Weiss WS. Enzinger & Weiss's Soft Tissue Tumors. 7<sup>th</sup> ed. Philadelphia, PA: Elsevier: 2020;1-14.

© 2021 Agarwal et al.; This is an Open Access article distributed under the terms of the Creative Commons Attribution License (http://creativecommons.org/licenses/by/4.0), which permits unrestricted use, distribution, and reproduction in any medium, provided the original work is properly cited.

Peer-review history:
The peer review history for this paper can be accessed here:
https://www.sdiarticle5.com/review-history/75841