

Asian Journal of Medicine and Health

Volume 22, Issue 11, Page 172-180, 2024; Article no.AJMAH.126652 ISSN: 2456-8414

# Updated Approaches to the Management of Complicated Peptic Ulcer Disease: A Narrative Review Focus on Bleeding, Perforation and Obstruction

# Kumar H.R.<sup>a++\*</sup>

<sup>a</sup> Taylors University School of medicine and Health Science, 47500 Selangor, Malaysia.

Author's contribution

The sole author designed, analysed, interpreted and prepared the manuscript.

Article Information

DOI: https://doi.org/10.9734/ajmah/2024/v22i111128

#### **Open Peer Review History:**

This journal follows the Advanced Open Peer Review policy. Identity of the Reviewers, Editor(s) and additional Reviewers, peer review comments, different versions of the manuscript, comments of the editors, etc are available here: https://www.sdiarticle5.com/review-history/126652

**Review Article** 

Received: 08/09/2024 Accepted: 11/11/2024 Published: 14/11/2024

## ABSTRACT

Complicated peptic ulcer disease are complications that occur from peptic ulcer disease and can be divided into bleeding peptic ulcer, perforated peptic ulcer and gastric outlet obstruction. The diagnosis and management of this condition is important, as bleeding peptic ulcer disease is managed by endoscopy and medical therapy. Perforated gastric ulcer is primarily treated by surgical closure of the ulcer which can be performed by an open or laparoscopic method. Gastric outlet obstruction is managed by endoscopic ballon dilatation with surgical bypass being reserved for failure of medical therapy. As complicated peptic ulcer is associated with a significant morbidity and mortality, we have conducted this review article to look at the management of complicated peptic ulcer disease.

++ Associate Professor of Surgery;

<sup>\*</sup>Corresponding author: E-mail: kharirajah@yahoo.com.my;

*Cite as:* H.R., Kumar. 2024. "Updated Approaches to the Management of Complicated Peptic Ulcer Disease: A Narrative Review Focus on Bleeding, Perforation and Obstruction". Asian Journal of Medicine and Health 22 (11):172-80. https://doi.org/10.9734/ajmah/2024/v22i111128.

Keywords: Bleeding peptic ulcer; perforated peptic ulcer; gastric outlet obstruction; endoscopic therapy; open surgery.

#### **1. INTRODUCTION**

Complicated peptic ulcer disease is a clinical spectrum that includes hemorrhage, perforation and obstruction. Medical therapy of peptic ulcer disease with proton pump inhibitors and helicobacter pylori eradication has seen a reduction of uncomplicated peptic ulcer disease but the incidence of complicated peptic ulcer disease has remained static. The incidence of bleeding peptic ulcer ranges from 19.4 to 57 patients per 100.000 population. The incidence of perforation accounts for 3.77 patients per 100,000 population. The risk factors for complicated peptic ulcer disease include the use of non-steroidal anti-inflammatory drugs (NSAID) and Aspirin (Lau et al. 2011).

The complications of peptic ulcer disease are now the most common acute admissions to the surgical ward despite improved management of peptic ulcer disease with anti-secretory therapy and helicobacter pylori eradication. Bleeding peptic ulcer is the most common complication and is seen in 10% to 20% of cases. The management of bleeding peptic ulcer is by resuscitation and endoscopic therapy with surgery being performed if there is failure of endoscopic therapy. Perforated peptic ulcer is the second most common complication and it is in 2% to 10% of cases. Helicobacter pylori infection is an important factor in the etiology of perforated peptic ulcer and the primary management is surgical closure with helicobacter pylori eradication. Gastric outlet obstruction is the third most common complication that is seen in 5% to 8% of cases. The management can be divided into non-operative therapy that includes anti-secretory therapy and endoscopic ballon dilatation. Operative therapy can be divided into resection like subtotal а or bypass gastrectomy surgery like а gastroenterostomy (Behrman 2005, Milosavljevic et al. 2011).

The World Society of Emergency Surgeons (WSES) in their guidelines on the management of perforated and bleeding peptic ulcer has recommended resuscitation and surgical treatment of perforated peptic ulcer, with laparoscopic surgery being the procedure of choice. Antimicrobial therapy is also essential for management of perforated peptic ulcer. For Bleeding peptic ulcer prompt resuscitation and endoscopic treatment is the first line of therapy, with surgery being reserved for failure of endoscopic therapy. The use of proton pump inhibitors and eradication of helicobacter pylori is essential for the management of both conditions (Tarasconi et al. 2020).

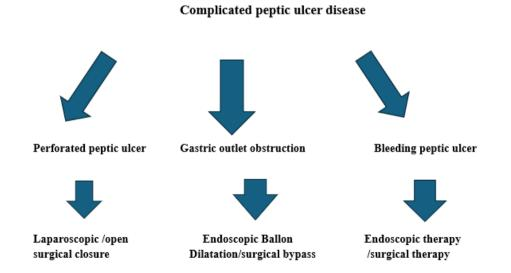

Fig. 1. Flowchart showing the treatment options for complicated peptic ulcer disease

The management of complicated peptic ulcer disease has seen a change in the trend of management. The management of bleeding peptic ulcer is primarily by endoscopic therapy with surgery being reserved for failure of this form of therapy. For perforated peptic ulcer the primary management is closure of the perforation surgically with laparoscopic closure of perforated gastric ulcer being the preferred treatment option and open surgical closure of the perforated gastric ulcer being reserved for patients who present with sepsis and signs of shock. For gastric outlet obstruction, endoscopic ballon dilatation is the primary treatment of choice with surgical bypass being reserved for failure of this form of therapy. We have conducted this review article to investigate the various management options. We conducted a literature review using PUBMED, Cochrane database of clinical reviews and Google scholar looking for clinical trial. observational studies, cohort studies systemic reviews, and meta-analysis from 1985 to 2024.We used the followina kevwords. "perforated peptic ulcer", "Bleeding peptic ulcer", "Gastric outlet obstruction", "endoscopic therapy "and "open surgery". All articles were in English language only. Further articles were obtained by manual cross referencing of the literature. Case reports and studies with less than 10 patients and editorials were excluded. Adult male and female patients were included in this study and pediatric patients were excluded.

## 2. DISCUSSION

## 2.1 Bleeding Peptic Ulcer

The incidence of bleeding peptic ulcer has seen a marked decrease over the past decade. It is seen in older patients with underlying comorbidities, the use of aspirin and non-steroidal anti-inflammatory drugs (NSAID). The mortality from bleeding peptic ulcer has been constant over the past few years in spite of improved endoscopic therapy, and reduced surgical therapy (Sadic et al. 2009, Feinman 2014). The risk stratification of patients with bleeding peptic ulcer can be done to categorize patients into low risk and high risk patients. The Glasgow Blatchford (GB) scoring system is ideal to identify low risk patients that can be managed as an outpatient. A score of less than 1 is associated with a need for intervention and death of 1%. The Rockall and Glasgow Blatchford (GB) score are used to identify patients at risk of treatment failure, with patients with a Rockall score of more

than 6 are associated with a high risk of rebleeding and death (Laursen et al. 2014. Chiu et al. 2010). The endoscopic appearance of a peptic ulcer can be used to assess the risk rebleeding, The Forrest of classification divides the appearance of the ulcer as active bleeding or non-bleeding visible vessel(Forrest 1A,1B, II A) for high risk patients and low risk patients with a flat, clean base ulcer(Forrest II C and III) (Gralnek et al. 2008).

In High-risk patients who have been presented with bleeding peptic ulcer, after the patients has been resuscitated. endoscopy should he performed within 24 hours from the onset of bleeding. Endoscopic therapy often establishes the diagnosis, achieves hemostasis and reduces the risk of rebleeding (Sung et al. 2018, Hegade et al. 2013. Orpen-Palmer et al. 2022). Immediate endoscopy is not recommended as the high-risk patient who has not been adequately resuscitated may deteriorate further when endoscopic intervention is done (Laine 2012). A randomized study by Lau et al looking at the mortality from bleeding in high risk bleeding peptic ulcer patients who underwent endoscopy with 6 hours against those that underwent endoscopy with 24 hours. This study concluded that there was no difference in the mortality between both the groups (Lau et al. 2020).

Endoscopic therapy for bleeding peptic ulcer can be divided into epinephrine injection of 1:10,000 or 1:20,000 in saline which is injected around the bleeding vessel, which then provides local vessel compression and tamponade effect. Electrocoagulation provides heat and coagulates the bleeding vessel, heater probe which allows transfer of heat over the surrounding tissues. Endo clips which are deployed over the bleeding vessels, over the proximal and distal end of the bleeding vessel. Combination therapy which utilizes injection of epinephrine with endo clip application is associated with better outcomes than monotherapy (Kovacs 2011, Barkun et al. 2019, Gralnek et al. 2015, Samuel et al. 2018, Wong et al. 2013, Alzoubaidi et al. 2019, Alali 2023, Wasserman et al. 2024).

Surgical therapy is indicated when there is failure of endoscopic therapy for bleeding gastric ulcer. The type of surgical response can be divided into a minimal surgical approach which involves underrunning of the bleeding peptic ulcer (ulcer plication) and a definitive surgical procedure like a vagotomy or gastrectomy which will stop the bleeding and prevent recurrence. The clinical state of the patient is important in deciding which surgical procedure that need to be performed (Chiu et al. 2014). Vagotomy and a drainage procedure is effective to stop the bleeding, but it is associated with an ulcer recurrence rate of 10% to 15%. Gastrectomy is associated with an ulcer recurrence rate of less than 1% but it has a higher morbidity and mortality (de la Fuente 2006. Lee et al. 2011. Hudnall et al. 2022). The location of the ulcer will determine which surgical procedure that need to be performed, a bleeding ulcer in the duodenum can be treated with underrunning of the bleeding vessel followed by a truncal vagotomy and a pyloroplasty. For ulcers over the duodenal bulb with scarring, then a subtotal gastrectomy or an antrectomy may need to be performed. Performing a gastrectomy is associated with a higher risk of duodenal dehiscence (Lau et al. 2000). The current trend in the surgical management of bleeding peptic is by performing decreasing acid ulcer reduction procedures like gastrectomy and this has seen a reduction in mortality and complication rates (Olufajo et al. 2020, Sarosi et al. 2005).

## 2.2 Perforated Peptic Ulcer

Perforated peptic ulcer is the second most common complication of peptic ulcer disease. The use of drugs like aspirin, non-steroidal antiinflammatory drugs (NSAID) and Helicobacter pylori have all been implicated in the etiology of perforated peptic ulcer disease. The most common site of perforation is the first part of the duodenum, followed by the antrum of the stomach. The clinical presentation is with upper abdominal pain followed by acute peritonitis and up to 35% of cases present with sepsis. The mortality rate from perforated peptic ulcer is up to 30% (Søreide et al. 2015, Svanes 2000). The

diagnosis of perforated peptic ulcer is confirmed by an erect chest x-ray or by a computerized tomography (CT). The management of perforated peptic ulcer is by surgical therapy which includes simple closure of the ulcer with an omental patch and a vagotomy or performing a partial gastrectomy for a large ulcer. The choice of which surgical procedure will depend on the patient. clinical presentation of the Conservative treatment for a sealed perforated peptic ulcer can be done for patients who present early and who are hemodynamically stable, but it is not routinely recommended (Chung et al. 2017, Weledji 2020, Bertleff et al. 2010).

The closure of the perforated peptic ulcer can be performed as an open or laparoscopic procedure. The closure is achieved by closing the perforated ulcer over an omental patch and this may be combined with a truncal vagotomy. Open closure of the perforated peptic ulcer is still the gold standard in the management of perforated peptic ulcer (Mouly et al. 2013, Leeman et al. 2013). There have been several studies that looked at the feasibility of laparoscopic closure of the perforated peptic ulcer and these studies concluded that laparoscopic closure of а perforated peptic ulcer was safe, effective and associated with reduced morbiditv and mortality (Siu al. 2002. Kim et 2022. et al. Tartaglia et al. 2023, Siow et al. 2018, Pereira et al. 2021).

The mortality from perforated peptic ulcer is due to patients' factors like increased age, the presence of co-morbidities like diabetes mellitus and hypertension. The onset of presentation is important as the delay in presentation and the presence of sepsis increases the morbidity and mortality (Thorsen et al. 2014, Thorsen et al. 2011, Hut et al. 2017).

Forrest Classification	Prevalence (%)	Risk of Rebleeding (%)
Ia	7%	55%
Ib	27%	50%
Iа	26%	43%
Πb	11%	22%
Πс	4%	10%
Ш	25%	5%

Source: Laine et al. 2012

#### 2.3 Gastric Outlet Obstruction

This is the third most common complication of peptic ulcer disease, and it is seen in 5% to 10% of cases. The clinical presentation is with upper abdominal pain and non-bilious vomiting, and they develop fluid and acid base balance abnormalities. On examination of the abdomen a succussion splash may be demonstrated. An gastrointestinal contrast series upper or computerized tomography may be used to establish the diagnosis. The diagnosis is confirmed by the inability to pass an endoscope through the pylorus. The management of gastric outlet obstruction can be divided into medical management which involves endoscopic ballon dilatation and helicobacter pylori eradication therapy. Surgical management involves performing a bypass like a gastrojejunostomy or a pyloroplasty (Jawa et al. 2013, Koop et al. 2019, Gisbert et al. 2002, Papanikolaou et al. 2022).

The medical management of gastric outlet obstruction is by endoscopic ballon dilatation, where a ballon catheter is passed through the pylorus and dilated for 5 to 10 minutes. The procedure is repeated over a period of 3 to 4 months to maintain patency of the pylorus. The success rate for ballon dilatation is up to 70% after 1 year and 50% after 3 years of therapy. Endoscopic dilatation is a safe procedure with the main complications being bleeding and perforation. Recurrence of symptoms after two years of therapy will indicate failure of therapy (Kochhar et al. 2004. Kochhar 2010. Cherian et al. 2011. Hamzaoui et al. 2015. Zare et al. 2019)

Surgical therapy for gastric outlet obstruction involves performing a bypass by either a pyloroplasty or a gastrojejunostomy. The two most common pyloroplasty surgeries are the Finney pyloroplasty and the Heineke - Mikulicz pyloroplasty. Both procedures involve opening the pylorus and first part of the duodenum, and the closure is performed in a transverse manner to maintain patency of the duodenum and stomach. In patients where there is extensive scarring of the duodenum, a gastrojejunostomy can be performed to bypass the obstruction. An ante-colic gastrojejunostomy is the most common bypass procedure that is performed. Gastrectomies are seldom performed for gastric outlet obstruction (Søreide et al. 2006, Søreide et al. 2014, Ellis 1987, lliklerden et al. 2021).

#### 3. CONCLUSION

The management of complicated peptic ulcer disease has seen a trend toward endoscopic and medical therapy. For bleeding peptic ulcer disease endoscopic therapy is the current first line therapy with surgery being reserved for failure of medical therapy. The mortality rate has remained static over the past few years. For perforated peptic ulcer, surgical closure of the perforation is the treatment of choice with laparoscopic repair being the preferred option if the service is available. The mortality from perforated peptic ulcer is high due to the risk of sepsis secondary from acute peritonitis. Gastric outlet obstruction is the least common complication from complicated peptic ulcer disease, and it is management with endoscopic ballon dilatation with surgery being reserved for failure of endoscopic therapy.

#### DISCLAIMER (ARTIFICIAL INTELLIGENCE)

Author(s) hereby declare that NO generative AI technologies such as Large Language Models (ChatGPT, COPILOT, etc.) and text-to-image generators have been used during the writing or editing of this manuscript.

#### CONSENT AND ETHICAL APPROVAL

It is not applicable.

## **COMPETING INTERESTS**

Author has declared that no competing interests exist.

#### REFERENCES

Alali, A. A., & Barkun, A. N. (2023). An update on the management of non-variceal upper gastrointestinal bleeding. \*Gastroenterology Reports (Oxford)\*, 11, goad011.

https://doi.org/10.1093/gastro/goad011

- Alzoubaidi, D., Lovat, L. B., & Haidry, R. (2019). Management of non-variceal upper gastrointestinal bleeding: Where are we in 2018? \*Frontline Gastroenterology, 10\*(1), 35-42. doi: 10.1136/flgastro-2017-100901.
- Barkun, A. N., Almadi, M., Kuipers, E. J., Laine,
  L., Sung, J., Tse, F., Leontiadis, G. I.,
  Abraham, N. S., Calvet, X., Chan, F. K. L.,
  Douketis, J., Enns, R., Gralnek, I. M.,
  Jairath, V., Jensen, D., Lau, J., Lip, G. Y.
  H., Loffroy, R., Maluf-Filho, F., Meltzer, A.

C., Reddy, N., Saltzman, J. R., Marshall, J. K., & Bardou, M. (2019). Management of nonvariceal upper gastrointestinal bleeding: Guideline recommendations from the International Consensus Group. \*Annals of Internal Medicine, 171\*(11), 805-822. https://doi.org/10.7326/M19-1795

- Behrman, S. W. (2005). Management of complicated peptic ulcer disease. \*Arch Surgery, 140\*(2), 201-208. https://doi.org/10.1001/archsurg.140.2.201
- Bertleff, M. J., & Lange, J. F. (2010). Perforated peptic ulcer disease: A review of history and treatment. \*Digestive Surgery\*, 27(3), 161-169.

https://doi.org/10.1159/000264653

- Cherian, P. T., Cherian, S., & Singh, P. (2007). Long-term follow-up of patients with gastric outlet obstruction related to peptic ulcer disease treated with endoscopic balloon dilatation and drug therapy. \*Gastrointestinal Endoscopy, 66\*(3), 491– 497.
  - https://doi.org/10.1016/j.gie.2006.11.016
- Chiu, P. W., & Lau, J. Y. (2014). What if endoscopic hemostasis fails?: Alternative treatment strategies: Surgery. \*Gastroenterology Clinics of North America\*, 43(4), 753-763. https://doi.org/10.1016/j.gtc.2014.08.006
- Chiu, P. W., & Sung, J. J. (2010). Acute nonvariceal upper gastrointestinal bleeding. \*Current Opinion in Gastroenterology, 26\*(5), 425-428. https://doi.org/10.1097/MOG.0b013e32833 d1746
- Chung, K. T., & Shelat, V. G. (2017). Perforated peptic ulcer – An update. \*World Journal of Gastrointestinal Surgery\*, 9(1), 1-12. https://doi.org/10.4240/wjgs.v9.i1.1
- de la Fuente, S. G., Khuri, S. F., Schifftner, T., Henderson, W. G., Mantyh, C. R., & Pappas, T. N. (2006). Comparative analysis of vagotomy and drainage versus vagotomy and resection procedures for bleeding peptic ulcer disease: Results of 907 patients from the Department of Veterans Affairs National Surgical Quality Improvement Program database. \*Journal of the American College of Surgeons\*, 202(1), 78-86. https://doi.org/10.1016/j.jamcollsurg.2005.0 9.001
- Ellis, H. (1987). Pyloric stenosis complicating duodenal ulceration. \*World Journal of Surgery, 11\*(3), 315–318. https://doi.org/10.1007/BF01658108

- Feinman, M., & Haut, E. R. (2014). Upper gastrointestinal bleeding. \*Surgical Clinics of North America, 94\*(1), 43-53. https://doi.org/10.1016/j.suc.2013.10.004
- Gisbert, J. P., & Pajares, J. M. (2002). Review article: Helicobacter pylori infection and gastric outlet obstruction—Prevalence of the infection and role of antimicrobial treatment. \*Alimentary Pharmacology & Therapeutics, 16\*(7), 1203–1208. https://doi.org/10.1046/j.1365-2036.2002.01275.x
- Gralnek, I. M., Barkun, A. N., & Bardou, M. (2008). Management of acute bleeding from a peptic ulcer. \*New England Journal of Medicine, 359\*(9), 928-937. https://doi.org/10.1056/NEJMra0706113
- Gralnek, I. M., Dumonceau, J. M., Kuipers, E. J., Lanas, A., Sanders, D. S., Kurien, M., Rotondano, G., Hucl, T., Dinis-Ribeiro, M., Marmo, R., Racz, I., Arezzo, A., Hoffmann, R. T., Lesur, G., de Franchis, R., Aabakken, L., Veitch, A., Radaelli, F., Salgueiro, P., Cardoso, R., Maia, L., Zullo, A., Cipolletta, L., & Hassan, C. (2015). Diagnosis and management of nonvariceal gastrointestinal hemorrhage: upper European Society Gastrointestinal of Endoscopy (ESGE) guideline. \*Endoscopy, 47\*(10), a1-46. https://doi.org/10.1055/s-0034-1393172
- Hamzaoui, L., Bouassida, M., Ben Mansour, I., Medhioub, M., Ezzine, H., Touinsi, H., & Azouz, M. M. (2015). Balloon dilatation in patients with gastric outlet obstruction related to peptic ulcer disease. \*Arab Journal of Gastroenterology, 16\*(3–4), 121–124.

https://doi.org/10.1016/j.ajg.2015.07.004

- Hegade, V. S., Sood, R., Mohammed, N., & Moreea, S. (2013). Modern management of acute non-variceal upper gastrointestinal bleeding. \*Postgraduate Medical Journal, 89\*(1056), 591-598. https://doi.org/10.1136/postgradmedj-2013-131842
- Hudnall, A., Bardes, J. M., Coleman, K., Stout, C., Regier, D., Balise, S., Borgstrom, D., & Grabo, D. (2022). The surgical management of complicated peptic ulcer disease: An EAST video presentation. \*Journal of Trauma and Acute Care Surgery\*, 93(1), e12-e16. https://doi.org/10.1097/TA.00000000003 636
- Hut, A., Tatar, C., Yıldırım, D., Dönmez, T., Ünal, A., Kocakuşak, A., & Akıncı, M. (2017). Is it

possible to reduce the surgical mortality and morbidity of peptic ulcer perforations? \*Turkish Journal of Surgery\*, 33(4), 267-273. https://doi.org/10

Iliklerden, Ü. H., Kalayci, T., & Kotan, M. Ç. (2021). Benign gastric outlet obstruction surgery: A tertiary center experience. \*Eastern Journal of Medicine, 26\*(3), 450– 456.

https://doi.org/10.5505/ejm.2021.47354

- Jawa, R. S., & Mercer, D. W. (2013). Gastric outlet obstruction. In \*Common Problems in Acute Care Surgery\* (pp. 227–248). Springer New York. https://doi.org/10.1016/B978-1-4160-0317-5.50028-5
- Kim, C. W., Kim, J. W., Yoon, S. N., Oh, B. Y., & Kang, B. M. (2022). Laparoscopic repair of perforated peptic ulcer: A multicenter, propensity score matching analysis. \*BMC Surgery\*, 22(1), 230. https://doi.org/10.1186/s12893-022-01681-1
- Kochhar, R., & Kochhar, S. (2010). Endoscopic balloon dilation for benign gastric outlet obstruction in adults. \*World Journal of Gastrointestinal Endoscopy, 2\*(1), 29–35. https://doi.org/10.4253/wjge.v2.i1.29
- Kochhar, R., Sethy, P. K., Nagi, B., & Wig, J. D. (2004). Endoscopic balloon dilatation of benign gastric outlet obstruction. \*Journal of Gastroenterology and Hepatology, 19\*(4), 418–422. https://doi.org/10.1111/j.1440-1746.2003.03283.x
- Koop, A. H., Palmer, W. C., & Stancampiano, F. F. (2019). Gastric outlet obstruction: A red flag, potentially manageable. \*Cleveland Clinic Journal of Medicine, 86\*(5), 345– 353.

https://doi.org/10.3949/ccjm.86a.18035

- Kovacs, T. O., & Jensen, D. M. (2011). Endoscopic therapy for severe ulcer bleeding. \*Gastrointestinal Endoscopy Clinics of North America, 21\*(4), 681-696. https://doi.org/10.1016/j.giec.2011.07.012
- Laine, L., & Jensen, D. M. (2012). Management of patients with ulcer bleeding. \*American Journal of Gastroenterology, 107\*(3), 345-360. https://doi.org/10.1038/ajg.2011.480
- Lau, J. Y. W., Yu, Y., Tang, R. S. Y., Chan, H. C. H., Yip, H. C., Chan, S. M., Luk, S. W. Y., Wong, S. H., Lau, L. H. S., Lui, R. N., Chan, T. T., Mak, J. W. Y., Chan, F. K. L., & Sung, J. J. Y. (2020). Timing of endoscopy for acute upper gastrointestinal bleeding. \*New England Journal of Medicine,

382\*(14),

https://doi.org/10.1056/NEJMoa1912484

1299-1308.

- Lau, J. Y., & Chung, S. C. (2000). Surgery in the acute management of bleeding peptic ulcer. Baillière's Best Practice & Research Clinical Gastroenterology, 14(3), 505-518. https://doi.org/10.1053/bega.2000.0094
- Lau, J. Y., Sung, J., Hill, C., Henderson, C., Howden, C. W., & Metz, D. C. (2011). Systematic review of the epidemiology of complicated peptic ulcer disease: Incidence, recurrence, risk factors and mortality. \*Digestion, 84\*(2), 102-113. https://doi.org/10.1159/000323958
- Laursen, S. B., Jørgensen, H. S., Schaffalitzky de Muckadell, O. B., & Danish Society of Gastroenterology and Hepatology. (2014). National consensus on management of peptic ulcer bleeding in Denmark 2014. \*Danmed J, 61\*(11), C4969.
- Lee, C. W., & Sarosi, G. A., Jr. (2011). Emergency ulcer surgery. \*Surgical Clinics of North America\*, 91(5), 1001-1013. https://doi.org/10.1016/j.suc.2011.06.008
- Leeman, M. F., Skouras, C., & Paterson-Brown, S. (2013). The management of perforated gastric ulcers. \*International Journal of Surgery\*, 11(4), 322-324. https://doi.org/10.1016/j.ijsu.2013.02.010
- Milosavljevic, T., Kostić-Milosavljević, M., Jovanović, I., & Krstić, M. (2011). Complications of peptic ulcer disease. \*Digestion, 29\*(5), 491-493. https://doi.org/10.1159/000331517
- Mouly, C., Chati, R., Scotté, M., & Regimbeau, J. M. (2013). Therapeutic management of perforated gastro-duodenal ulcer: Literature review. \*Journal of Viscernal Surgery\*, 150(5), 333-340. https://doi.org/10.1016/j.jviscsurg.2013.07. 001
- Olufajo, O. A., Wilson, A., Yehayes, B., Zeineddin, A., Cornwell, E. E., & Williams, M. (2020). Trends in the surgical management and outcomes of complicated peptic ulcer disease. \*American Surgeon\*, 86(7), 856-864. https://doi.org/10.1177/0003134820939929
- Orpen-Palmer, J., & Stanley, A. J. (2022). Update on the management of upper gastrointestinal bleeding. \*BMJ Medicine, 1\*(1), e000202. https://doi.org/10.1136/bmjmed-2022-000202
- Papanikolaou, I. S., & Siersema, P. D. (2022). Gastric outlet obstruction: Current status and future directions. \*Gut and Liver,

16\*(5),

667–675.

https://doi.org/10.5009/gnl210327

- Pereira, A., Santos Sousa, H., Gonçalves, D., Lima da Costa, E., Costa Pinho, A., Barbosa, E., & Barbosa, J. (2021). Surgery for perforated peptic ulcer: Is laparoscopy a new paradigm? \*Minimally Invasive Surgery\*, 2021, 8828091. https://doi.org/10.1155/2021/8828091
- Sadic, J., Borgström, A., Manjer, J., Toth, E., & Lindell, G. (2009). Bleeding peptic ulcer time trends in incidence, treatment and mortality in Sweden. \*Alimentary Pharmacology and Therapeutics, 30\*(4), 392-398. https://doi.org/10.1111/j.1365-2036.2009.04058.x
- Samuel, R., Bilal, M., Tayyem, O., & Guturu, P. (2018). Evaluation and management of non-variceal upper gastrointestinal bleeding. \*Disease Monographs, 64\*(7), 333-343. https://doi.org/10.1016/j.disamonth.2018.0 2.003
- Sarosi, G. A., Jr., Jaiswal, K. R., Nwariaku, F. E., Asolati, M., Fleming, J. B., & Anthony, T. (2005). Surgical therapy of peptic ulcers in the 21st century: More common than you think. \*American Journal of Surgery\*, 190(5), 775-779. https://doi.org/10.1016/j.amjsurg.2005.07.0 19
- Siow, S. L., Mahendran, H. A., Wong, C. M., Hardin, M., & Luk, T. L. (2018). Laparoscopic versus open repair of perforated peptic ulcer: Improving outcomes utilizing a standardized technique. \*Asian Journal of Surgery\*, 41(2), 136-142. https://doi.org/10.1016/j.asjsur.2016.11.004
- Siu, W. T., Leong, H. T., Law, B. K., Chau, C. H., Li, A. C., Fung, K. H., Tai, Y. P., & Li, M. K. (2002). Laparoscopic repair for perforated peptic ulcer: A randomized controlled trial. \*Annals of Surgery\*, 235(3), 313-319. https://doi.org/10.1097/00000658-200203000-00001
- Søreide, K., Sarr, M. G., & Søreide, J. A. (2006). Pyloroplasty for benign gastric outlet obstruction—Indications and techniques. \*Scandinavian Journal of Surgery, 95\*(1), 11–16.

https://doi.org/10.1177/1457496906095001 03

Søreide, K., Thorsen, K., & Søreide, J. A. (2014). Strategies to improve the outcome of emergency surgery for perforated peptic ulcer. \*British Journal of Surgery, 101\*(1), e51–e64. https://doi.org/10.1002/bjs.9368

- Søreide, K., Thorsen, K., Harrison, E. M., Bingener, J., Møller, M. H., Ohene-Yeboah, M., & Søreide, J. A. (2015). Perforated peptic ulcer. \*Lancet\*, 386(10000), 1288-1298. https://doi.org/10.1016/S0140-6736(15)00276-7
- Sung, J. J., Chiu, P. W., Chan, F. K. L., Lau, J. Y., Goh, K. L., Ho, L. H., Jung, H. Y., Sollano, J. D., Gotoda, T., Reddy, N., Singh, R., Sugano, K., Wu, K. C., Wu, C. Y., Bjorkman, D. J., Jensen, D. M., Kuipers, E. J., Lanas, A. (2018). Asia-Pacific working group consensus on non-variceal upper gastrointestinal bleeding: An update 2018. \*Gut, 67\*(10), 1757-1768. https://doi.org/10.1136/gutjnl-2018-316276
- Svanes, C. (2000). Trends in perforated peptic ulcer: Incidence, etiology, treatment, and prognosis. \*World Journal of Surgery\*, 24(3), 277-283. https://doi.org/10.1007/s002689910045
- Tarasconi, A., Coccolini, F., Biffl, W. L., Tomasoni, M., Ansaloni, L., Picetti, E., Molfino, S., Shelat, V., Cimbanassi, S., Weber, D. G., Abu-Zidan, F. M., Campanile, F. C., Di Saverio, S., Baiocchi, G. L., Casella, C., Kelly, M. D., Kirkpatrick, Α. W., Leppaniemi, A., Moore, E. E., Peitzman, A., Fraga, G. P., Ceresoli, M., Maier, R. V., Wani, I., Pattonieri, V., Perrone, G., Velmahos, G., Sugrue, M., Sartelli, M., Kluger, Y., & Catena, F. (2020). Perforated bleeding peptic ulcer: and WSES guidelines. \*World Journal of Emergency Surgerv. 15\*, 3. https://doi.org/10.1186/s13017-019-0283-9
- Tartaglia, D., Strambi, S., Coccolini, F., Mazzoni, A., Miccoli, M., Cremonini, C., Cicuttin, E., & Chiarugi, M. (2023). Laparoscopic versus open repair of perforated peptic ulcers: Analysis of outcomes and identification of predictive factors of conversion. \*Updates in Surgery\*, 75(3), 649-657. https://doi.org/10.1007/s13304-022-01391-6
- Thorsen, K., Glomsaker, T. B., von Meer, A., Søreide, K., & Søreide, J. A. (2011). Trends in diagnosis and surgical management of patients with perforated peptic ulcer. \*Journal of Gastrointestinal Surgery\*, 15(8), 1329-1335. https://doi.org/10.1007/s11605-011-1482-1
- Thorsen, K., Søreide, J. A., & Søreide, K. (2014). What is the best predictor of mortality in perforated peptic ulcer disease? A

population-based, multivariable regression analysis including three clinical scoring systems. *Journal of Gastrointestinal Surgery*, 18(7), 1261-1268. https://doi.org/10.1007/s11605-014-2485-5 Wasserman, R. D., Abel, W., Monkemuller, K., Yeaton, P., Kesar, V., & Kesar, V. (2024). Non-variceal upper gastrointestinal bleeding and its endoscopic management. *Turkish Journal of Gastroenterology*, 35(8), 599-608. https://doi.org/10.5152/tjg.2024.23507 Weledji, E. P. (2020). An overview of gastroduodenal perforation. *Frontiers in	<ul> <li>Surgery*, 7, 573901. https://doi.org/10.3389/fsurg.2020.573901</li> <li>Wong, S. H., &amp; Sung, J. J. (2013). Management of GI emergencies: Peptic ulcer acute bleeding. *Best Practice &amp; Research Clinical Gastroenterology, 27*(5), 639-647. https://doi.org/10.1016/j.bpg.2013.08.003</li> <li>Zare, E., Raeisi, H., Honarvar, B., &amp; Lankarani, K. B. (2019). Long-term results of endoscopic balloon dilatation for gastric outlet obstruction caused by peptic ulcer disease. *Middle East Journal of Digestive Diseases, 11*(4), 218–224. https://doi.org/10.15171/mejdd.2019.152</li> </ul>		
<b>Disclaimer/Publisher's Note:</b> The statements, opinions and data contained in all publications are solely those of the individual author(s) and contributor(s) and not of the publisher and/or the editor(s). This publisher and/or the editor(s) disclaim responsibility for any injury to people or property resulting from any ideas, methods, instructions or products referred to in the content.			

© Copyright (2024): Author(s). The licensee is the journal publisher. This is an Open Access article distributed under the terms of the Creative Commons Attribution License (http://creativecommons.org/licenses/by/4.0), which permits unrestricted use, distribution, and reproduction in any medium, provided the original work is properly cited.

Peer-review history: The peer review history for this paper can be accessed here: https://www.sdiarticle5.com/review-history/126652